



Oesophageal Conduit – a Cause of Diffuse Mediastinal Uptake on Thyroid Scintigraphy

Özefagial Kanal-Tiroid Sintigrafisinde Diffüz Mediastinal Tutulum Nedeni

Luke I. Sonoda¹, Kottekkattu K. Balan²

¹Mount Vernon Hospital, Paul Strickland Scanner Centre, Middlesex, United Kingdom

²Addenbrooke's Hospital, Nuclear Medicine, Cambridge, United Kingdom

Abstract

^{99m}Tc-pertechnetate scintigraphy plays an essential role in the management of a variety of thyroid and parathyroid disorders. The authors report an unusual case of mediastinal tracer distribution of ^{99m}Tc-pertechnetate and ^{99m}Tc-MIBI in relation to an oesophageal conduit following oesophago-gastrectomy and reconstructive surgery on thyroid scintigraphy. This is a rare but important cause of diffuse mediastinal uptake on thyroid scintigraphy. An awareness of abnormal anatomy as well as altered physiological tracer uptake would help to avoid any diagnostic pitfall.

Key words: Esophagectomy, scintigraphy, mediastinum, ^{99m}Tc-pertechnetate, tissue distribution

Özet

^{99m}Tc-pertechnetat sintigrafisi, çeşitli tiroid ve paratiroid hastalıklarının yönlendirilmesinde önemli bir rol oynar. Yazarlar, özofagogastrektomi ve rekonstrüktif cerrahi sonrası oluşan özefagial kanala bağlı olarak tiroid sintigrafisinde izlenen olağandışı mediastinal ^{99m}Tc-pertechnetat ve ^{99m}Tc-MIBI dağılımını rapor etmektedir. Bu durum, tiroid sintigrafisinde diffüz mediastinal tutulumun nadir ama önemli bir nedenidir. Anatomik bozukluk ya da bozulmuş fizyolojik dağılımın farkına varılması, tanısal güçlükleri önlemeye yardımcı olacaktır.

Anahtar kelimeler: Özefajektomi, sintigrafi, mediasten, ^{99m}Tc perteknetat, doku dağılımı

Introduction

In the management of thyroid and parathyroid disorders, ^{99m}Tc-pertechnetate scintigraphy and ^{99m}Tc-MIBI scintigraphy are commonly used to image and localise the lesions. However, the uptake of these tracers may not be organ specific to the target tissues of interest. It is therefore important to recognize altered physiological and pathological tracer uptake patterns in the event of abnormal anatomy, often due to previous surgery. We present a patient with an altered tracer uptake due to previous oesophago-gastric surgery in ^{99m}Tc-pertechnetate and ^{99m}Tc-MIBI scintigraphy.

Case Report

A 76-year-old woman with elevated serum calcium (2.64 mmol/l) and PTH (177 pmol/l) was referred to the nuclear medicine department for parathyroid imaging in order to pre-operatively localise a parathyroid adenoma. She underwent early and delayed scanning of the neck and mediastinum after intravenous injection of 600 MBq ^{99m}Tc-methoxyisobutylisonitrile (MIBI). The images showed uniform tracer uptake in the thyroid with a focus of abnormal activity below the lower pole of the left lobe. In addition, faint, diffusely increased uptake was noted in the mediastinum to the right of midline (Figure 1). In an effort to exclude

Address for Correspondence: Luke I. Sonoda MD, Paul Strickland Scanner Centre, Mount Vernon Hospital, Northwood, Middlesex, HA6 2RN, United Kingdom
Phone: +44 (0) 1923 844751 E-mail: luke@sonoda.co.uk **Received:** 26.11.2011 **Accepted:** 10.02.2012



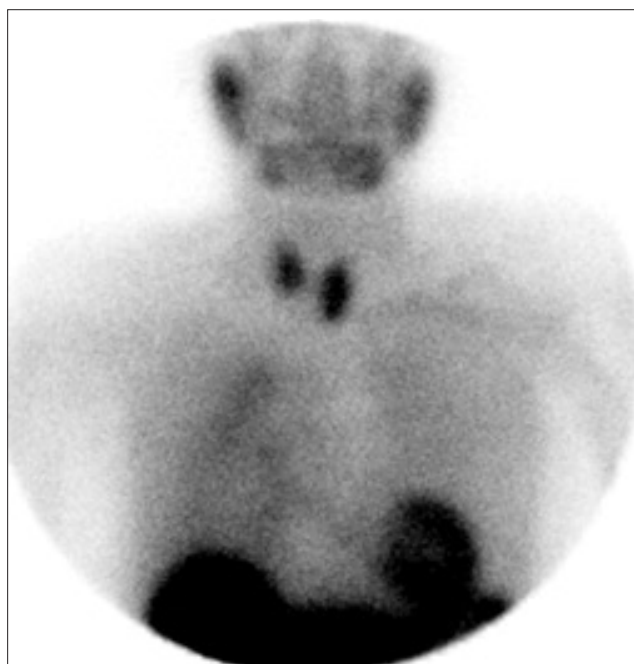

Figure 1. ^{99m}Tc -MIBI scan showing uniform tracer uptake in the thyroid with a focus of abnormal activity below the lower pole of the left lobe. In addition there is faint, diffuse increased uptake in the mediastinum to the right of midline.

multinodular goitre as a cause of false positive parathyroid adenoma, a ^{99m}Tc -pertechnetate study was performed on a separate day. This showed no abnormal uptake in the lower pole of the left lobe of thyroid thereby confirming the presence of a parathyroid adenoma. Further, there was persistent mediastinal activity, suggesting uptake in a hollow organ (Figure 2). This uptake remained unchanged, albeit with reduced intensity, on repeat imaging after the patient was given a glass of water to drink (Figure 3). Review of the chest radiograph (Figure 4) and case notes revealed that the patient had previously undergone oesophago-gastrectomy and reconstructive surgery for a gastric pathology. It was therefore concluded that the mediastinal uptake of pertechnetate observed in this patient was presumably due to ingested salivary activity in the oesophageal conduit. As to the mediastinal ^{99m}Tc -MIBI uptake, this has been earlier reported in a patient with oesophagitis (1).

Literature Review and Discussion

^{99m}Tc -pertechnetate scintigraphy has been invaluable in the management of a variety of thyroid and parathyroid disorders (2). A good understanding of the physiological distribution of the tracer is however important in identifying artefacts since most of them are caused by normal secretion into body fluids or tissues. An awareness of the pathological conditions that produce unusual appearances may also help to avoid diagnostic pitfalls.

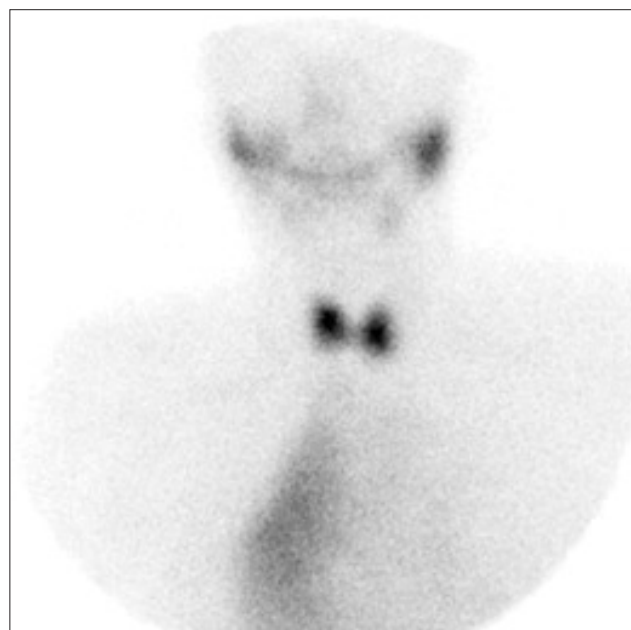

Figure 2. ^{99m}Tc -pertechnetate scan showing no abnormal uptake in the lower pole of the left lobe of thyroid. Together with the appearance in Fig. 1, the finding confirms the presence of a parathyroid adenoma. There is also persistent mediastinal activity suggesting uptake in a hollow organ.

A wide spectrum of potentially misleading physiological and non-physiological process may cause mediastinal uptake on ^{99m}Tc -pertechnetate scintigraphy, most common conditions include substernal extension of the thyroid, secreted activity in the oesophagus, intrathoracic thyroid tissue, metaplastic gastric mucosa (Barrett's oesophagus) and gastric mucosa in hiatus hernia (3,4,5,6). Other uncommon causes are: metastatic thyroid carcinoma, ingested activity in the oesophagus in achalasia, tumours with functioning thyroid tissue, thymoma and intrathoracic gastric cyst (7,8,9,10,11).

^{99m}Tc -MIBI is commonly used in myocardial perfusion scintigraphy (12) and in parathyroid scintigraphy (13). More recently it has also been applied in breast scintigraphy (14). It is considered that MIBI is sequestered within the mitochondria (15), therefore a tissue with a large number of mitochondria such as myocardial cells and oxyphil cells of abnormal parathyroid glands in primary hyperparathyroidism (16) may take up MIBI avidly and retain longer.

Interestingly, it has been long known that patients with oesophagitis may show a ^{99m}Tc MIBI uptake along the oesophagus as an incidental finding in cardiac ^{99m}Tc MIBI scintigraphy (17). Evaluation of the usefulness of Tc MIBI scintigraphy to detect oesophagitis has been performed with relatively high sensitivity (100%) and specificity (77%) (1). In our case report, the patient had a previous oesophago-gastrectomy and hence was expected to have a degree of reflux oesophagitis.



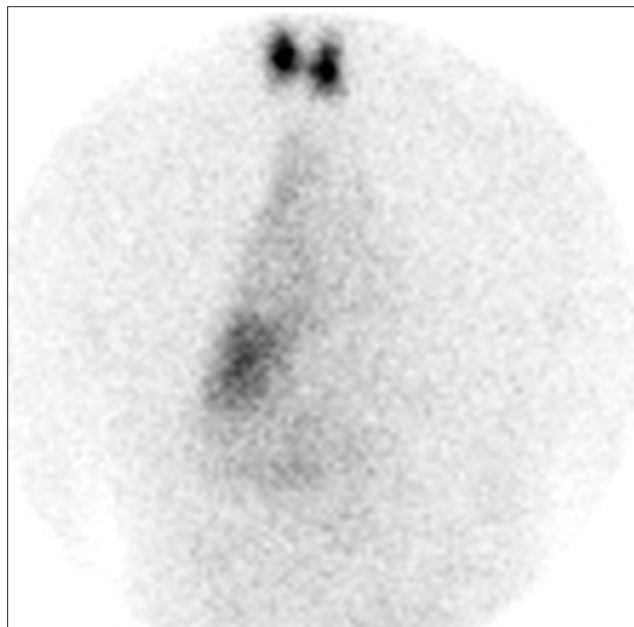

Figure 3. Repeated ^{99m}Tc -pertechnetate study following a glass of water to drink. Albeit with reduced intensity, the mediastinal uptake remains unchanged.

References

1. Kao CH, Fang J, Tsai SC, Yung-Jen H, Sun SS. Detection of esophagitis by $\text{tc-}^{99\text{m}}$ -methoxyisobutylisonitrile chest spect. *Journal of Nuclear Medicine* 2000;41:1969-1972.
2. Leslie WD, Dupont JO, Bybel B, Riese KT. Parathyroid $\text{tc-}^{99\text{m}}$ -sestamibi scintigraphy: Dual-tracer subtraction is superior to double-phase washout. *European Journal of Nuclear Medicine and Molecular Imaging* 2002;29:1566-1570.
3. Lin DS. Thyroid imaging - mediastinal uptake in thyroid imaging. *Seminars in Nuclear Medicine* 1983;13:395-396.
4. Smith JR, Oates E. Radionuclide imaging of the thyroid gland: Patterns, pearls, and pitfalls. *Clinical Nuclear Medicine* 2004;29:181-193.
5. Ho Y, Hicks R. Hiatus hernia: A potential cause of false-positive iodine-131 scan in thyroid carcinoma. *Clinical Nuclear Medicine* 1998; 23:621-622.
6. Grossman M. Gastroesophageal reflux - potential source of confusion in technetium thyroid scanning - case-report. *Journal of Nuclear Medicine* 1977;18:548-549.
7. Bekis R, Durak H. Intrathoracic stomach causing a pitfall on thyroid imaging. *Clinical Nuclear Medicine* 1998;23:848-849.
8. Peksoy I, Kiratli PO, Sari O, Erbas B. Achalasia in a patient with scleroderma false-positive ectopic thyroid scintigraphy. *Clinical Nuclear Medicine* 2000;25:931-931.
9. Misaki T, Lida Y, Kasagi K, Konishi J. First impressions - unusual extrathyroidal uptake. *Journal of Nuclear Medicine* 1998;39:1650.
10. Wilson RL, Cowan RJ. $\text{Tc-}^{99\text{m}}$ pertechnetate uptake in a thymoma - case-report. *Clinical Nuclear Medicine* 1982;7:149-150.
11. Kamoi I, Nishitani H, Oshiumi Y, Ichiya Y, Matsuura K, Ikeda K, Kajiwarra M, Kitano A. Intra-thoracic gastric cyst demonstrated by $\text{tc-}^{99\text{m}}$ pertechnetate scintigraphy. *American Journal of Roentgenology* 1980;134:1080-1081.
12. Heo J, Hermann GA, Iskandrian AS, Askenase A, Segal BL. New myocardial perfusion imaging agents - description and applications. *American Heart Journal* 1988;115:1111-1117.
13. O'Doherty MJ, Kettle AG, Wells P, Collins RE, Coakley AJ. Parathyroid imaging with technetium- $^{99\text{m}}$ -sestamibi - preoperative localization and tissue uptake studies. *Journal of Nuclear Medicine* 1992;33:313-318.
14. Xu H-B, Li L, Xu Q. $\text{Tc-}^{99\text{m}}$ sestamibi scintimammography for the diagnosis of breast cancer: Meta-analysis and meta-regression. *Nuclear Medicine Communications* 2011;32:980-988.
15. Chiu ML, Kronauge JF, Piwnicaworms D. Effect of mitochondrial and plasma-membrane potentials on accumulation of hexakis (2-methoxyisobutylisonitrile) technetium(i) in cultured mouse fibroblasts. *Journal of Nuclear Medicine* 1990;31:1646-1653.
16. Sandrock D, Merino MJ, Norton JA, Neumann RD. Parathyroid imaging by tc/tl scintigraphy. *European Journal of Nuclear Medicine* 1990;16:607-613.
17. Bienenstock EA, Rush C. $\text{Tc-}^{99\text{m}}$ sestamibi esophageal activity during myocardial imaging. *Clinical Nuclear Medicine* 1998;23:259-261.



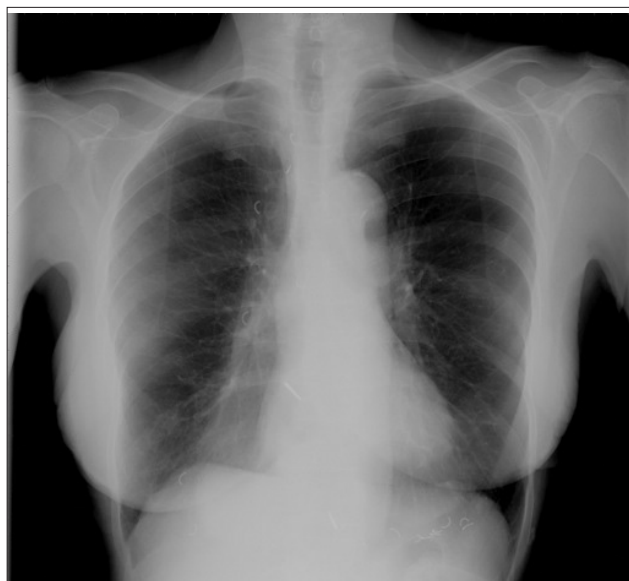

Figure 4. Frontal chest radiograph showing oesophageal conduit with multiple surgical clips in the mediastinum to the right of midline.